NCT60

B 93



Cornell University
Library

The original of this book is in
the Cornell University Library.

There are no known copyright restrictions in
the United States on the use of the text.

<http://www.archive.org/details/cu31924020548586>

Cornell University Library
NC 760.B93

Living anatomy,



3 1924 020 548 586

fr

LIVING & ANATOMY



BY CECIL·L·
BURNS·R·B·A·
& ROBERT·J·
COLENSO·M·D·

PLATE I



Trapezius

Deltoidæus
Pectoralis major
Triceps

Brachialis anticus
Biceps
Supinator longus
Extensor carpi radialis longior

Extensor carpi radialis brevior
Extensor communis digitorum
Extensor carpi ulnaris
Extensor primi internodii pollicis
Extensor secundi internodii pollicis

Sterno-claudo-mastoideus

Brachialis anticus
Biceps
Supinator longus
Extensor carpi radialis longior
Extensor carpi radialis brevior

Vastus internus

Vastus externus
Gracilis
Adductor longus
Rectus femoris
Pectineus
Sartorius
Iliacus
Tensor fasciæ
Gluteus medius
Rectus abdominis
Obliquus externus

Serratus magnus
Latissimus dorsi



PLATE II

Infraspinatus

Teres minor
Teres major

Deltoides

Triceps (outer head)

Brachialis anticus

Supinator longus

Extensor carpi
radialis longior

Extensor carpi
radialis brevior

Extensor communis
digitorum

Extensor carpi
ulnaris

Flexor carpi ulnaris

Flexor communis
digitorum

Obliquus externus

Gluteus medius

Gluteus maximus

(Hamstrings)

Biceps

Gastrocnemius

Sterno-cleido-
mastoides

Trapezius

Rhomboides

Latissimus dorsi

Obliquus externus

Gluteus medius

Tensor fasciae
femoris

Vastus externus



Patella

Soleus

Peroneus
longus



PLATE III



Teres major (and minor)
Infra: pinatus

Trapezius
Deltoides

Brachialis anticus
Supinator longus

Extensor carpi radialis longior
Extensor ossis metacarpi pollicis
Extensor communis digitorum
Extensor carpi ulnaris

Latisissimus dorsi
Trapezius

Obliquus externus

Gluteus medius

Gluteus maximus

Gastrocnemius
Soleus

Abductor hallucis

Tibialis anticus
(tendon)
Tibialis posticus
(tendon)
Soleus

Vastus internus

Gluteus maximus
Gluteus medius
Tensor fasciae
femoris
(Achilles tendon)
Extensor brevis
digitorum

Splenius
Sterno-cleido-mastoidaeus
Trapezius
Rhomboidaeus maior
Infra: pinatus
Teres minor
Deltoidaeus
Teres major
Triceps
Brachialis anticus
Extensor carpi ulnaris
Flexor carpi ulnaris
Flexor sublimis digitorum
Palmaris longus
Flexor carpi radialis



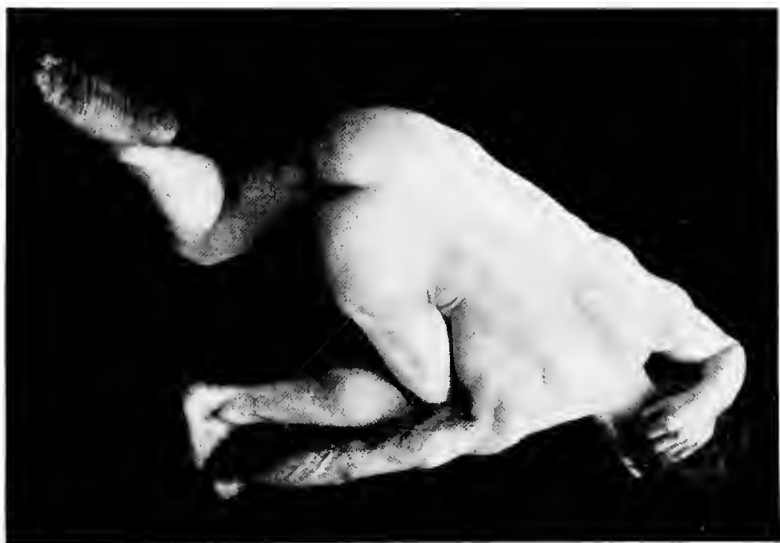

PLATE IV

Trapezius
Omo-hyoideus
Scalenus anticus

Splenius
Sterno-cleido-mastoideus



Deltoides
Pectoralis major

Triceps
Biceps
Supinator longus
Obliquus externus
Extensor carpi radialis longior
Extensor carpi radialis brevior

Gluteus medius
Gluteus celsus metacarpi pollicis
Extensor primi internodi pollicis
Tensor fasciae femoris
Gluteus maximus (fascia)

Vastus externus

Gastrocnemius

Extensor brevis pedis

Extensor longus digitorum
Extensor proprius pollicis (tendon)
Tibialis anticus (tendon)

Soleus

Gastrocnemius

Sartorius (tendinous expansion)
Vastus internus
Rectus femoris
Sartorius
Adductor longus
Flexor longus digitorum
Tibialis posticus (tendon)
Tibialis anticus (tendon)
Abductor hallucis

Digastricus (posterior belly)
Digastricus (anterior belly)
Deltoides
Pectoralis major

Biceps
Supinator longus
Extensor carpi radialis longior
Extensor communis digitorum
Extensor carpi ulnaris

Rectus abdominis

Iliacus et pectineus
Sartorius
Adductor longus
Gracilis
Adductor magnus
Semitendinosus
Rectus femoris
Vastus internus

Gastrocnemius
Tibialis anticus
Soleus
Tibialis posticus
Extensor longus digitorum

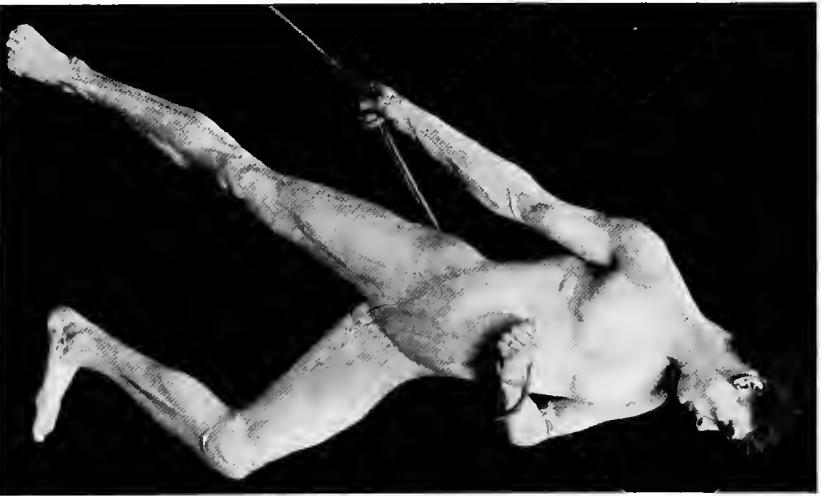

PLATE V

Splenius
Trapezius
Infraspinatus
Teres minor
Teres major
Deltoides

Sterno-clavido-mastoides

Deltoides

Triceps

Supinator longus

Extensor carpi radialis longior

Latissimus dorsi
Obliquus externus

Gitus medius

Tensor fasciae femoris

Gitus maximus

Rectus femoris

Vastus externus

Biceps (insertion)

Gastrocnemius

Soleus

Peroneus longus

Extensor longus digitorum (tendon)



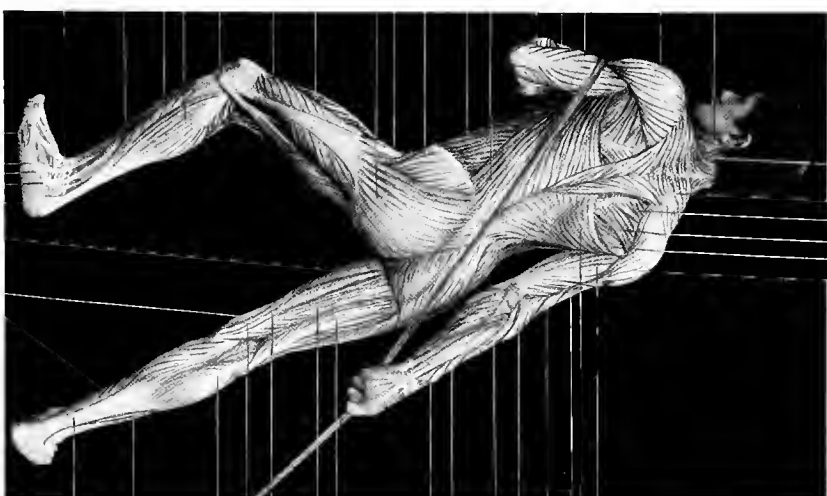

Triceps
Latissimus dorsi
Dreohialis anticus
Supinator longus
Extensor carpi radialis longior
Extensor carpi radialis brevior
Extensor ossis metacarpi pollicis
Extensor primi internodii pollicis
Biceps
Semitendinosus
Seminembranosus
Gracilis
Gastrocnemius (outer head)
Soleus
(Achilles tendon)



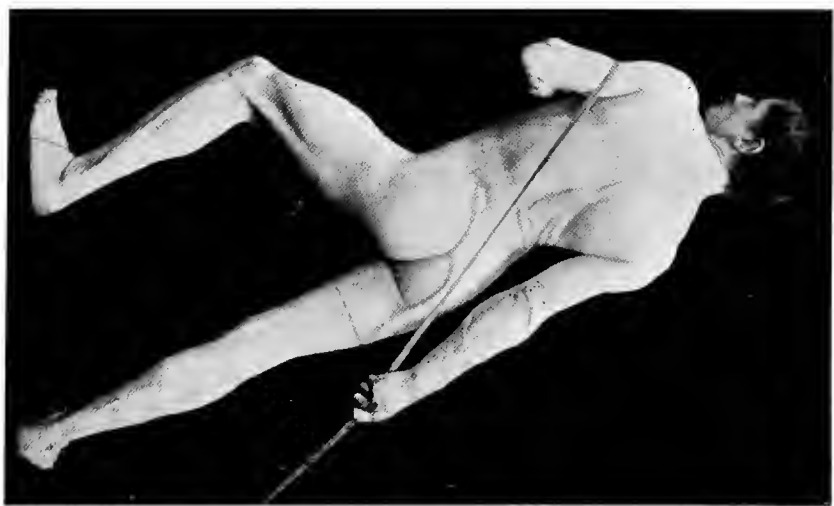

Abductor minimi digiti
Peroneus tertius (tendon)
Peroneus brevis (tendon)
Peroneus longus (tendon)

Adductor longus

Sartorius
Soleus

PLATE VI

Brachialis anticus
Biceps
Coraco-brachialis
Deltoidene
Pectoralis major



Extensor communis digitorum
Extensor indicis
Flexor carpi ulnaris
Flexor carpi radialis
Flexor carpi radialis

Triceps
Teres major
Latissimus dorsi
Serratus magnus
Rectus abdominis
Obliquus externus
Gluteus medius
Tensor fasciae femoris
Iliacus et psoas
Sartorius
Adductor longus
Rectus femoris
Vastus externus

Tibialis anticus

Extensor longus digitorum
Extensor proprii pollicis

Tibialis posticus
Soleus
Gastrocnemius
Sartorius (tendinous expansion)
Gracilis
Extensor proprii pollicis (tendon)

Sterno-cleido-mastoideus
Trapezius
Pectoralis major
Deltoidens
Biceps
Brachialis anticus
Supinator longus
Extensor carpi radialis
longior
Extensor carpi radialis
breuior
Extensor ossis metacarpi
primi interoselli
pollicis

Vastus internus
Sartorius (tendon)
Gastrocnemius
Tibialis anticus
Soleus
Tibialis posticus
Extensor longus digitorum

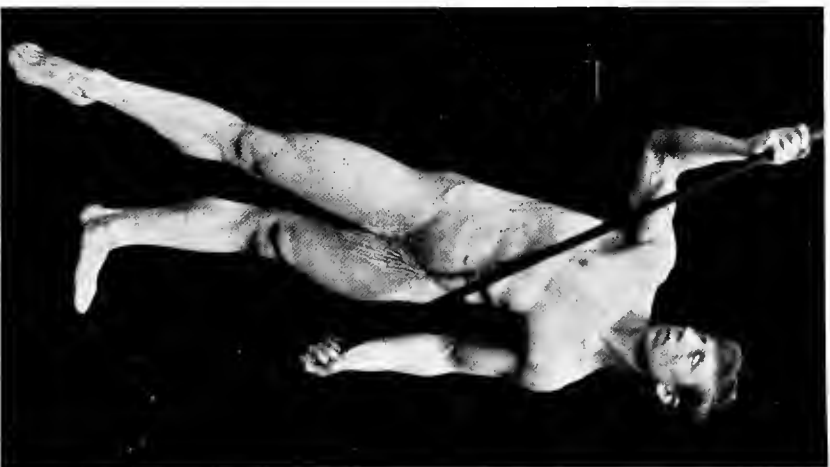

PLATE VII

Deltoidaeus

Biceps

Brachialis anticus

Extensor carpi radialis longior

Extensor carpi radialis brevior

Extensor communis digitorum

Extensor ossis metacarpi pollicis

Extensor primi internodii pollicis

Extensor secundi internodii pollicis



Supinator longus

Extensor carpi radialis longior

Extensor carpi radialis brevior

Triceps

Deltoidaeus

Triceps

Extensor communis digitorum

Extensor carpi ulnaris

Triceps

Teres major

Infraspinatus

Teres minor

Rhomboideus major

Latissimus dorsi

Obliquus externus

Guttenus medius

Tensor fasciae femoris

Guttenus maximus

Vastus externus

Biceps

Semitendinosus

Semimembranosus

Gracilis

Adductor longus

(Strip of fascia)

Gastrocnemius (outer head)

Gastrocnemius (inner head)

Soleus

Percutaneus longus

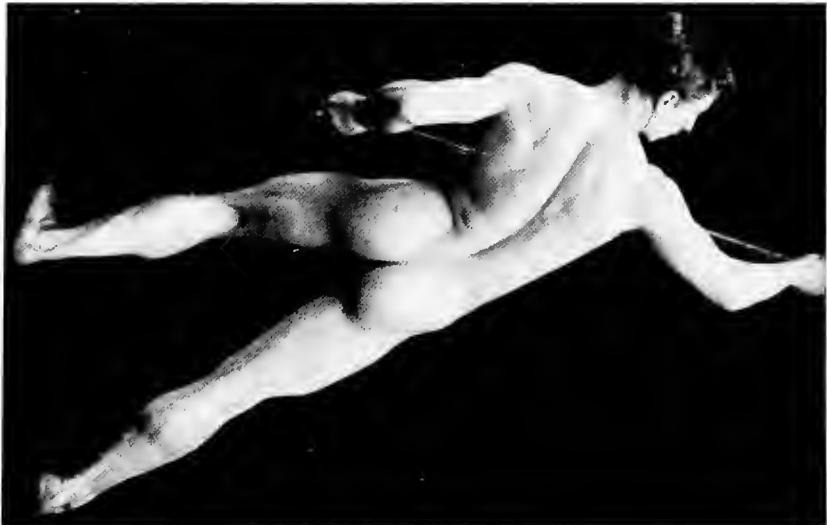

PLATE VIII

Extensor primi internodii pollicis
Extensor ossis metacarpi pollicis
Extensor carpi radialis brevis

Extensor carpi radialis longior
Supinator longus

Brachialis anticus
Biceps

Coraco-brachialis
Deltodeus
Pectoralis major

Digastricus (anterior belly)
Digastricus (posterior belly)
Sternocleido-mastoideus

Levator anguli scapulae
Trapezius
Deltodeus

Biceps

Brachialis anticus

Extensor carpi
ulnaris
Flexor carpi ulnaris
Flexor digitorum
Flexor sublimis
Flexor carpi radialis
Pronator radii teres

Triceps

Teres major
Latissimus dorsi

Serratus magnus

Obliquus externus

Rectus abdominis

Gluteus medius

Tenax fasciae
femorals

Vastus externus

Rectus femoris

Sartorius

Vastus internus

Flexor sublimis
digitorum
Flexor carpi ulnaris
Palmaris longus
Flexor carpi radialis
Pronator radii teres

Iliacus (and psoas)

Pectineus
Rectus femoris
Adductor longus
Gracilis

Semimembraneus
Semitendinosus

Sartorius

Gastrocnemius
Tibialis anticus
Soleus

Tibialis posticus
Tibialis anticus
(dorsum)

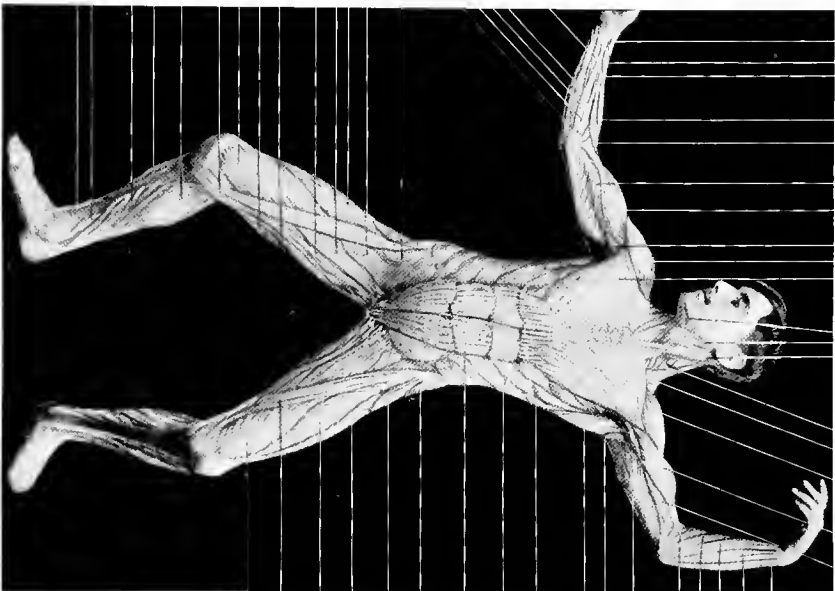

PLATE IX

Trapezius
 Deltoides
 Biceps
 Brachialis anticus
 Supinator longus
 Extensor carpi radialis longior
 Extensor carpi radialis brevior
 Extensor ossis metacarpi pollicis
 Extensor primi internodii pollicis



Biceps
 (Hamstring origins)
 Gluteus maximus
 Peroneus longus (tendon)

Extensor secundi inter-
 nodii pollicis (tendon)
 Extensor communis
 digitorum
 Anconaeus
 Triceps (tendon)
 Teres major
 Teres minor
 Infraspinatus
 Latissimus dorsi
 Obliquus externus
 Biceps (end of tendon
 on hum.)
 Gastrocnemius
 Extensor longus
 digitorum
 Soleus
 (Extensor tendone)

PLATE X

Palmaris longus
(Supinator and extensor)
Tendons
Flexor carpi radialis
Flexor sublimis digitorum
Flexor carpi ulnaris
Anconeus



Gastrocnemius
Vastus internus
Sartorius
Iliacus et psoae
Gracilis
Semimembraneus
Semitendinosus
Gastrocnemius
Soleus
Tibialis posticus
(tendon)

Brachialis anticus
Biceps
Triceps
Deltoidens
Teres major
Latissimus dorsi
Pectoralis major
Rectus abdominis
Obliquus externus
Sartorius
Rectus femoris
Vastus internus
(Elevating tendons)
Tibialis anticus

PLATE XI

Supinator longus
(Mass of extensors of hand),
Trapezius

Deltoidaeus

Triceps
Biceps

Brachialis anticus
(Supinators)

Deltoidaeus
Teres major
Teres minor

Rhomboideus major
Latissimus dorsi
Serratus magnus

Obliquus externus

Gluteus medius

Gluteus maximus

Tensor fasciae femoris

Rectus femoris

Vastus externus

Scarp of fascia

Tibialis anticus

Extensor longus
digitorum
Peroneus tertius



Latissimusdorsi

Gluteus medius

Gluteus maximus

(Fascia over greater tuberosity)
Vastus externus (origin)

Biceps

Semiflendinosus

Semimem bransus

Gastrocnemius

Peronsus longus (et brevis)

Soleus
Gastrocnemius
Biceps
Semitandinosus

Gracilis
Sartorius
Vastus internus

Soleus

PLATE XII

(pollicis)
 Extensor ossis metacarpi
 Extensor carpi radialis
 brevior
 Extensor carpi radialis
 longior et supinator
 longus
 Biceps

 Deltoides

 Trapezius
 Deltoides

 Brachialis anticus
 Supinator longus
 Extensor carpi radialis
 longior
 Extensor carpi radialis
 brevior
 Extensor communis
 digitorum



Flexor carpi ulnaris
 Flexor sublimis digi-
 torum carpi radialis
 Pronator radii lateris

Triceps
 Coracobrachialis
 Latissimus dorsi
 Pectoralis major

Sartorius
 Rectus femoris

Vastus externus
 Vastus internus

Gastrocnemius
 Soleus
 Tibialis posterior
 Tibialis anticus

Abductor hallucis
 Gracilis
 Pectineus et iliacus
 Adductor longus
 Sartorius
 Vastus internus
 Sartorius (tendinous end of)
 Gastrocnemius
 Soleus

Extensor ossis meta-
 carpi pollicis
 Extensor primi inter-
 nodi pollicis

Extensor secundi in-
 ternodi pollicis

Latissimus dorsi
 Serratus magnus
 Obliquus externus

Rectus abdominis
 Gluteus medius

Gluteus maximus et
 minimus (union)
 Vastus externus

Rectus femoris

Biceps (tendinous in-
 sertion)

Gastrocnemius
 Tibialis anticus

(tendon)
 Peroneus tertius
 Extensor longus
 digitorum

PLATE XIII

Extensor carpi ulnaris
 Extensor communis digitorum
 Extensor carpi radialis brevis
 Extensor carpi radialis longior
 Supinator longus
 Brachialis anticus
 Triceps
 Deltoides
 Trapezius
 Deltoides
 Biceps
 Brachialis anticus
 Supinator longus
 Extensor carpi radialis longior
 Extensor carpi radialis brevis
 Extensor primi internodii pollicis



Extensor ossis metacarpi
 pollicis
 Anconeus
 Triceps
 Teres major
 Latissimus dorsi
 Obliquus externus
 Gluteus medius
 Tensor fasciae femoris
 Gluteus maximus
 Vastus externus
 Biceps (tendon)
 Gastrocnemius
 Solene
 Peroneus longus
 Extensor longus digitorum



(Mass of flexors of hand)

Solene
 (Peroneus longus et brevis)

Gastrocnemius
 Semitendinosus (tendon)
 Semimembranosus (tendon)
 Semimembranosus
 Adductor magnus
 Semitendinosus

PLATE XIV

- Extensor communis digitorum
- Extensor secundus pollicis
- Extensor primi interossei
- Extensor ossis metacarpi pollicis
- Extensor carpi radialis brevis
- Extensor carpi radialis longior
- Supinator longus
- Brachialis anticus
- Biceps
- Triceps
- Deltoides
- Trapezius
- Teres major
- Teres minor
- Infraspinatus
- Latissimus dorsi
- Gltens medius
- Gltens maximus
- Biceps
- Semitendinosus
- Adductor magnus
- Gracilis
- Sartorius
- Vastus internus



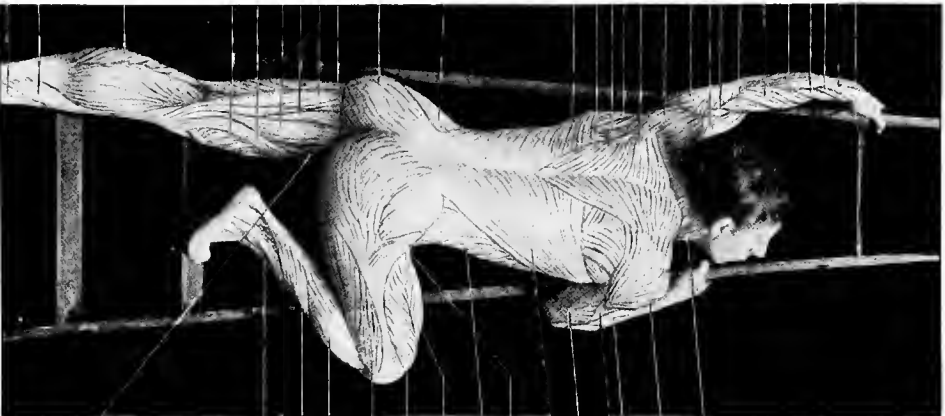

- Sterno-cleido-mastoides
- Deltoides
- (Extensors of hand)
- Brachialis anticus
- Triceps
- Latissimus dorsi
- Tensor fasciae femoris
- Obliquus externus
- Rectus femoris
- Vastus externus
- Biceps
- Gastrocnemius
- Soleus
- Peroneus longus (et brevis)
- Peroneus tertius (antius)
- Adductor longus



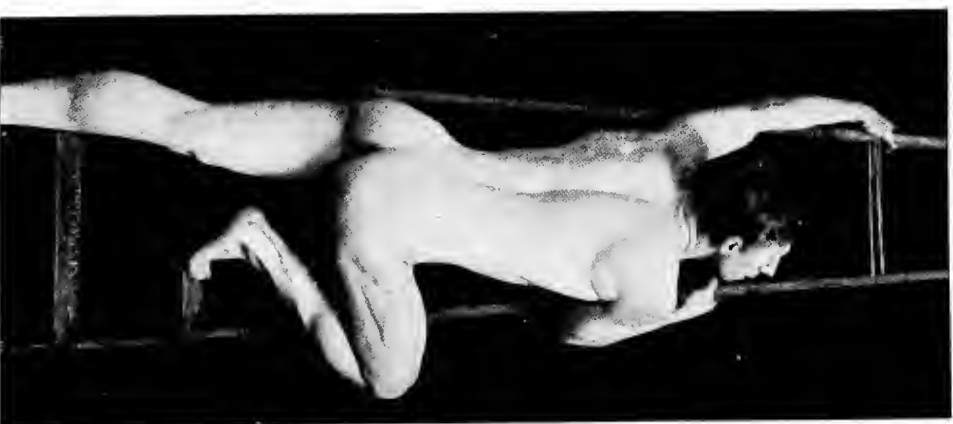

Extensor secundus internodi pollicis
 Extensor primi internodi pollicis
 Extensor ossis metacarpi pollicis
 Extensor carpi radialis brevis
 Extensor carpi radialis longior
 Supinator longus
 Biceps
 Brachialis anticus

(Mass of extensors of hand)
 Supinator longus
 Triceps
 Pectoralis major
 Serratus magnus

Rectus abdominis
 Tensor fasciae femoris
 Rectus femoris
 Vastus internus
 Sartorius
 Gastrocnemius
 Soleus
 Tibialis anticus
 Vastus externus



Tibialis anticus
 Extensor longus digitorum
 Peroneus tertius (anticus)

Extensor communis digitorum
 Extensor carpi ulnaris
 Triceps
 Deltoides
 Infraepinatus
 Latissimus dorsi
 Trapezium
 Latissimus dorsi
 Gluteus medius
 Gluteus maximus
 Semitendinosus
 Biceps
 Gastrocnemius
 Soleus
 Peroneus longus



PLATE XVI

Extensor carpi ulnaris
Extensor communis digitorum

Extensor carpi radialis longior
Supinator longus



Extensor carpi radialis brevior
(Mass of flexors of hand)

Triceps
Brachialis anticus
Biceps

(Outer fold of axilla)
Pectoralis major

Obliquus externus

Pectus abdominis

Tensor fasciae femoris
Sartorius

Vastus externus
Pectus femoris

Vastus internus
(Common tendon of quadriceps)

Tibialis anticus

Tibialis anticus (tendon)
Extensor proprius pollicis

Flexor sublimis digitorum
Flexor carpi ulnaris
Extensor carpi ulnaris

Anconeus

Brachialis anticus
Triceps
Biceps
Coraco brachialis
Deltoides
Teres major

Latissimus dorsi

Obliquus externus

Gluteus medius

Tensor fasciae femoris
(Strip of fascia)
Vastus externus

(Fascia covering head of fibula)

Gastrocnemius

Soleus

Extensor longus digitorum
Peroneus tertius (anticus)
Peroneus longus (tendon)



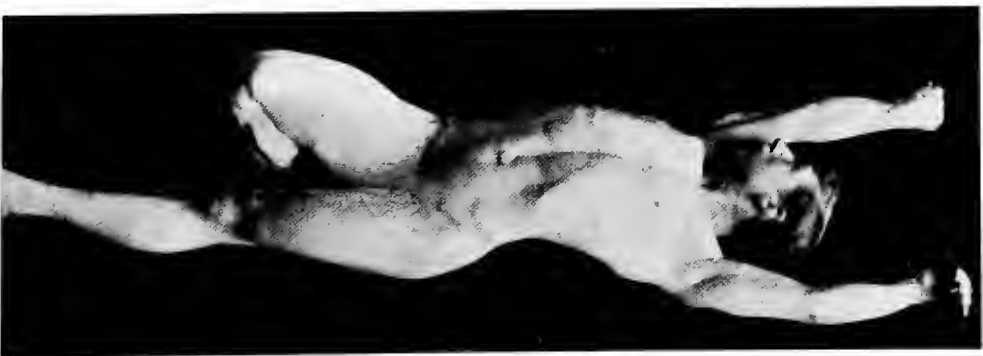

PLATE XVII

Extensor secundi internodi pollicis
Extensor primi internodi pollicis
Extensor ossis metacarpi pollicis
Extensor carpi radialis brevis
Extensor carpi radialis longior
Extensor communis digitorum

Deltoidæus
Trapezius

Latissimus dorsi

Gluteus medius

Gluteus maximus

Adductor magnus

Vastus internus
Sartorius
Gracilis
Semiembraynosus
Semitendinosus

Gastrocnemius

Extensor brevis digitorum



Extensor primi internodi pollicis
Extensor ossis metacarpi pollicis
Extensor carpi radialis brevis
Extensor carpi ulnaris
Flexor carpi ulnaris
Flexor carpi radialis
Anconeus
Extensor carpi radialis longior
Supinator longus
Tiriceps

Deltoidæus
Teres major
Teres minor
Infraspinatus
Rhomboidæus major
Latissimus dorsi

Sartorius magnus

Obliquus externus

Gluteus medius

Tensor fasciæ femoris

Gluteus maximus

Rectus femoris

Vastus externus

Biceps (tendon)
Semitendinosus (tendon)

Gastrocnemius
Soleus
Extensor communis digitorum

Peronei (longus et brevis)
Peroneus tertius (anticus)



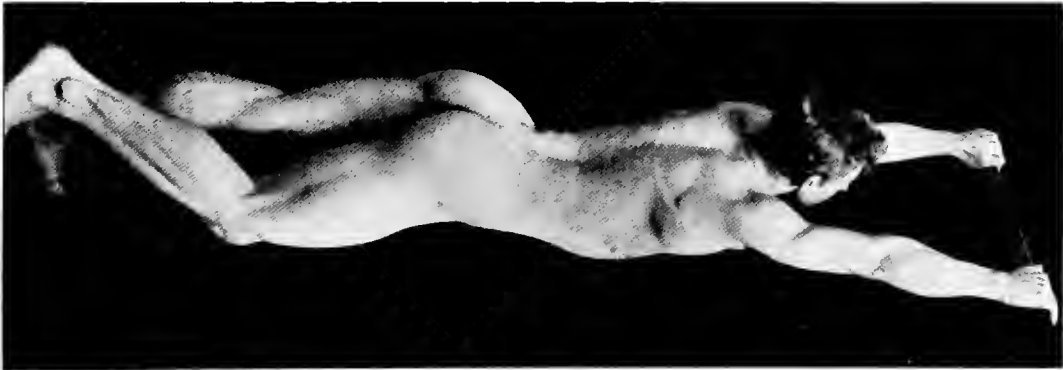

PLATE XVIII

Vastus internus

Tibialis anticus
Extensor communis digitorum
Extensor minimi digiti
Extensor longus digitorum
Extensor carpi ulnaris
Flexor carpi ulnaris
Flexor communis digitorum

Flexor brevis digitorum
Peroneus anticus (tendon)

Vastus externus
Biceps
Rectus femoris
Tensor fasciae femoris
Peroneus longus

Soleus

Gastrocnemius



Extensor primi internodii pollicis
Extensor ossis metacarpi pollicis
Extensor communis digitorum
Extensor carpi radialis brevis

Extensor carpi radialis longior
Supinator longus
Brachialis anticus

Biceps

Deltoides

Masseter
Temporalis

Sternocleidomastoideus
Trapezius
Deltoides
Infraspinatus
Teres minor
Teres major
Latissimus dorsi

Obliquus externus

Gluteus medius
Gluteus maximus



PLATE XIX



Extensor brevis digitorum

Extensor longus digitorum
Peroneus tertius
Peroneus longus
Soleus

Gastrocnemius

Vastus externus
Biceps
Rectus femoris

Tibialis anticus (right)
Tibialis anticus (left)

Vastus internus

Rectus femoris

Sartorius

Pectoralis major

Sternocleidomastoides
Splenius
Levator anguli scapulae
Scalenus anticus
Omohyoides
Deltoides
Trapezius
Trapezoidus
Teres minor
Biceps
Pectoralis anticus
Supinator longus
Triceps
Extensor carpi radialis longior
Extensor carpi radialis prior
Extensor communis digitorum
Extensor carpi ulnaris
Obliquus externus
Sartorius
Tensor fasciae femoris
Gluteus maximus

PLATE XX

Splenius
Sternocleidomastoideus
Supinator longus
Extensor carpi radialis longior
Extensor carpi radialis brevior
Extensor communis digitorum

Trapezius
Deltoides

Triceps

Extensor carpi radialis longior
Extensor carpi radialis brevior
Extensor communis digitorum

Latisimus dorsi
Obliquus externus
Gluteus medius

Gluteus maximus

Biceps
(Strip of fascia)
Vastus externus
Rectus femoris

Gastrocnemius

Soleus

Extensor longus digitorum

Percutis tertius (anterior)

Extensor brevis digitorum



Tibialis anticus
Vastus internus
Sartorius
Adductor longus
Adductor magnus
Semitendinosus
Gracilis
Semimembranosus
Sartorius

(Origin of pronator and flexor)
Brachialis anticus
Triceps (inner head)
Biceps

Pectoralis major
Rectus abdominis

Pectineus
Adductor longus

Rectus femoris
Vastus internus

Gastrocnemius
Soleus
Tibialis posticus
Tibialis anticus (tendon)
Extensor longus digitorum (tendon)



PLATE XXI

Extensor primi internodii pollicis
 Extensor ossis metacarpi pollicis
 Extensor carpi radialis brevis
 Extensor carpi radialis longior
 Supinator longus
 Brachialis anticus
 Triceps
 Deltoides
 Splenius
 Trapezius
 Trapezius
 Deltoides
 Triceps



Teres major
 Latissimus dorsi
 Serratus magnus
 Rectus abdominis
 Gluteus medius
 Tensor fasciae
 latae
 Rectus femoris
 Vastus externus
 Biceps (tendon)
 Soleus
 Tibialis anticus
 Extensor longus
 digitorum
 Peroneus tertius
 (anticus)

Peroneus longus
 Peroneus brevis
 (Achilles tendon)
 Biceps
 Adductor magnus
 Gracilis
 Semimembranosus
 Sartorius
 Gastrocnemius
 Soleus
 Tibialis posticus

Gluteus medius
 Gluteus maximus
 Semitendinosus
 Biceps

PLATE XXII

Sterno-cleido-mastoideus
Trapezius

Deltoides

Pectoralis major (tendon)
Biceps
Brachialis anticus
Supinator longus, &c.
Extensor communis digitorum



Sartorius (expansion)
(Inner hamstring tendons)
Gastrocnemius
Tibialis anticus

Tibialis anticus

Extensor longus digitorum

Deltoides

Biceps
Brachialis anticus
Supinator longus
Extensor carpi radialis longior
Extensor carpi radialis brevior
Extensor communis digitorum
Vastus internus

(Mass of flexors)
Latissimus dorsi
Serratus magnus
Obliquus externus
Gluteus medius

Gluteus et tensor fasciae
Biceps
Rectus femoris
Vastus externus
(Achilles tendon)
Tibialis posterior (tendon)
Abductor hallucis

Peroneus longus
Peroneus tertius (anticus)
Peroneus brevis (tendon)



PLATE XXIII

Tibialis anticus
Extensor communis digitorum

Tibialis anticus

Tibialis posticus, &c.
(Achilles tendon)

Extensor longus digitorum
Extensor brevis digitorum
Peroneus tertius (anticus)
Peronei (longus et brevis)
(Achilles tendon)

Sartorius
Gracilis
Adductor magnus
Semi-tendinosus
Semi-membranosus

Gluteus maximus

Gluteus medius

Latisissimus dorsi

Flexor communis digitorum
Flexor carpi radialis
Pronator radii terans

Interossei
Extensor secundus internodii pollicis

Vastus externus

Extensor primi internodii pollicis

Extensor ossis metacarpi pollicis

Extensor carpi radialis brevis

Extensor carpi radialis longior

Supinator longus

Brachialis anticus

Biceps

Deltoidens

Sterno-cleido-mastoideus

Splenius

Trapezius



Infraspinatus

Triceps

Biceps

Brachialis anticus



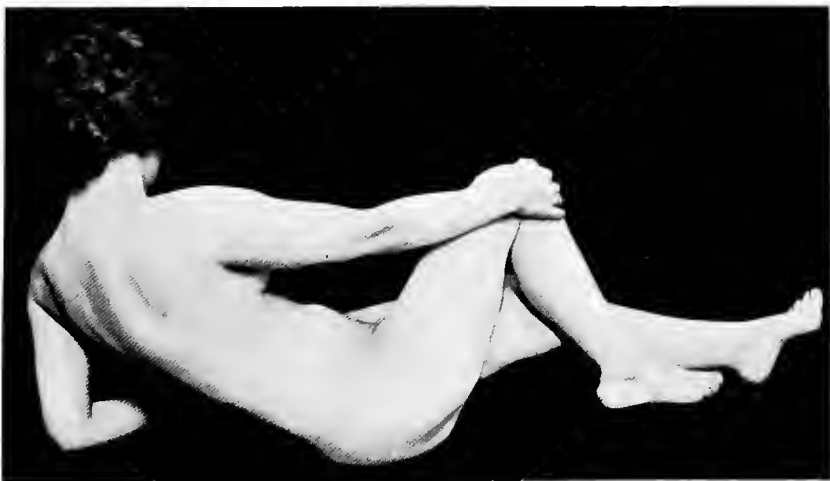

PLATE XXIV ^{KV}

Rectus abdominis
 Iliacus et psoae
 Pectineus
 Adductor longus
 Gracilis



Vastus internus
 Vastus externus
 Sartorius
 Rectus femoris
 (Strip of fascia)
 Biceps
 Tensor fasciae femoris
 Gluteus maximus
 Gluteus medius
 Obliquus externus
 Serratus magnus
 Latissimus dorsi
 Extensor secundi
 internodii pollicis

Splenius
 Levator anguli scapulae
 Sterno-clavico-mastoideus
 Trapezinus
 Deltoidens
 Pectoralis major
 Triceps
 Brachialis anticus
 Biceps
 Supinator longus
 Brachialis anticus
 Extensor carpi radialis longior
 Pronator radii teres
 Flexor carpi radialis
 Extensor carpi radialis brevior
 Extensor communis digitorum
 Extensor ossis metacarpi
 pollicis
 Extensor primi internodii
 pollicis



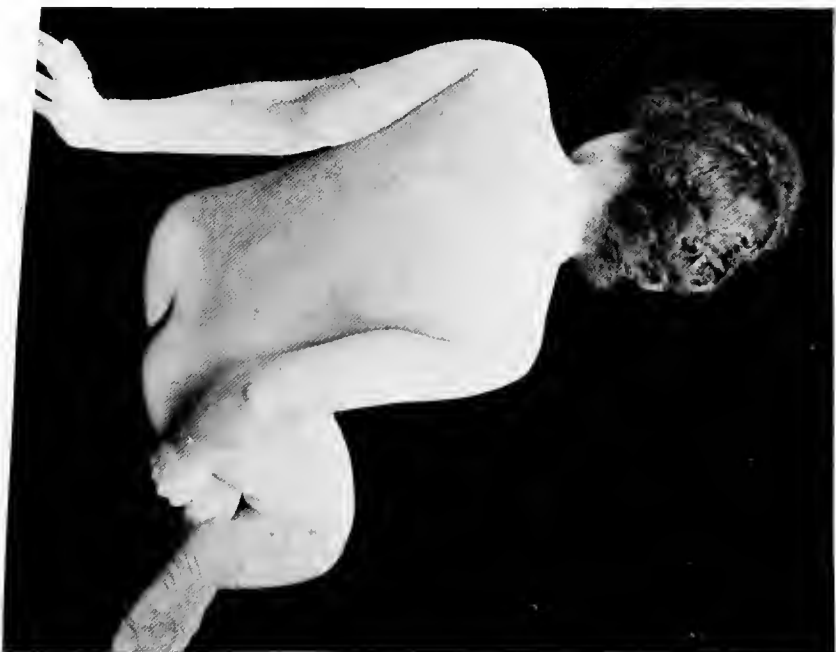

PLATE XXV



Splenius
Sterno-cleido-mastoidens
Deltoidens
Infraspinatus
Teres minor
Teres major
Latissimus dorsi
Triceps
Supinator longus
Extensor carpi radialis longior
(Mass of flexors)
Extensor carpi ulnaris
Extensor communis digitorum
Extensor carpi radialis brevis
Extensor ossis metacarpi
pollicis
Extensor primi internodii
pollicis
Extensor secundi internodii
pollicis

Flexor carpi ulnaris
(tendon)
Obliquus externus
Obliquus externus
Gluteus medius
Gluteus maximus



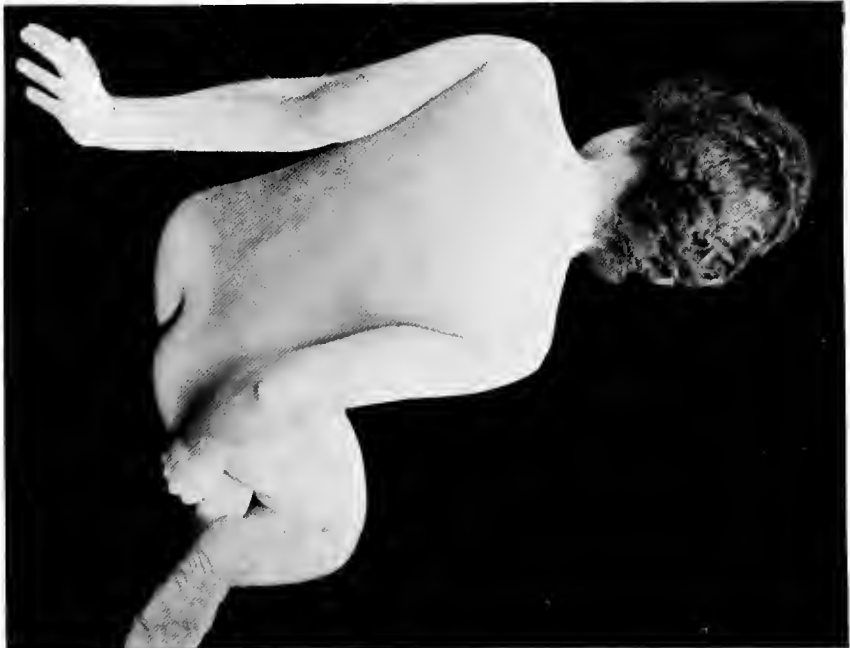

Rhomboidens major
Biceps
Brachialis anticus
Pectus femoris
Vastus externus
Tensor fasciae femoris
(fascia)
Biceps (tendon)
Gastrocnemius
Soleus
Tibialis anticus
Peroneus longus
Peroneus tertius

PLATE XXVI

Supinator longus, &c.
Triceps (outer head)

Coraco-brachialis
Deltoidæus
Triceps (tendon)

Teres minor
Teres major

Serratus magnus

Latisissimus dorsi

Obliquus externus

Rectus abdominis

Sartorius
Tensor fasciæ
femorale
Gluteus medius
Gluteus maximus



Sternocleidomastoideus

Pectoralis major

Iliacus

Rectus femoris (right)
Rectus femoris (left)

Vastus externus

(Head of fibula)
Græco-tibialis (tendon of outer head)

Tibialis anticus

Soleus

Peronei (longus et brevis)
Extensor longus digitorum

Peroneus tertius (articular)



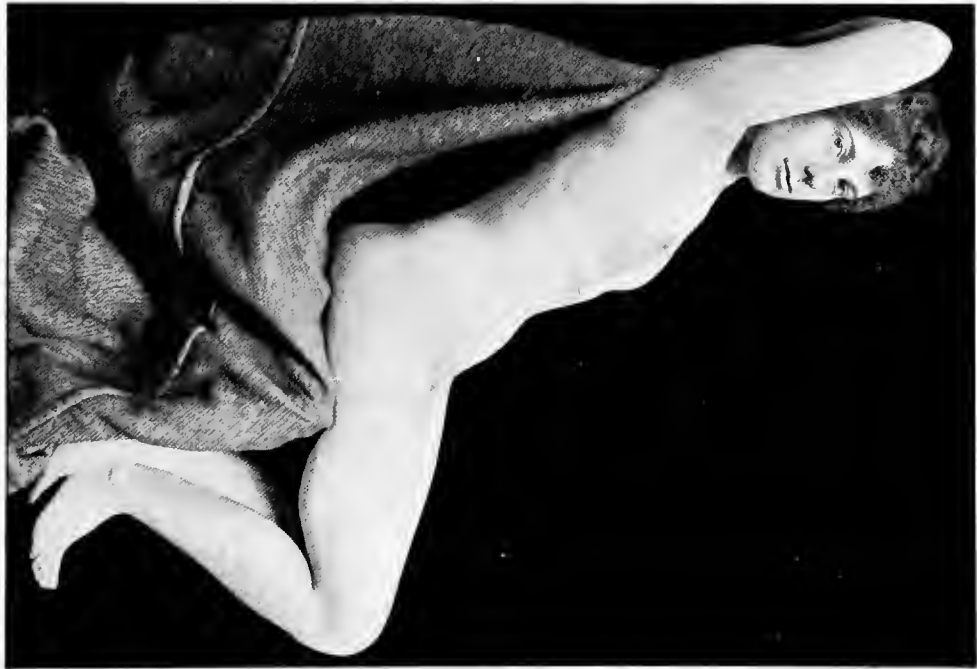

PLATE XXVII

Sterno-cleido mastoideus
 Levator anguli scapulae
 Splenius
 Trapezius



Deltoides

Biceps
 Brachialis anticus
 Supinator longus
 Extensor carpi radialis
 Anconeus Brevior
 Extensor carpi radialis
 Extensor communis
 Extensor, occipitalis
 Extensor, occipitalis
 Flexor communis
 digitorum

Sartorius
 Rectus femoris
 Tensor fasciae femoris
 Gluteus medius
 Gluteus maximus
 Biceps



Pectoralis major

(Outline of right breast)

Serratus magnus

Obliquus externus

Rectus abdominis

Rectus abdominis

Vastus internus (right)
 Vastus externus (left)

Gastrocnemius
 Soleus
 Digitorum
 Extensor longus
 Soleus (right)
 Flexor communis
 Tibialis anticus
 Extensor propol. pollicis

Peroneus tertius (anticus)
 Peronei (longus et brevis)

PLATE XXVIII

Sternocleidomastoideus

Trapezius

Latissimus dorsi
Serratus magnus

Rectus abdominis

Obliquus externus

Gluteus medius
Tensor fasciae latae
Iliacus et psoas

Pectineus

Adductor longus
Sartorius
Gracilis

Rectus femoris
Vastus externus

Vastus internus



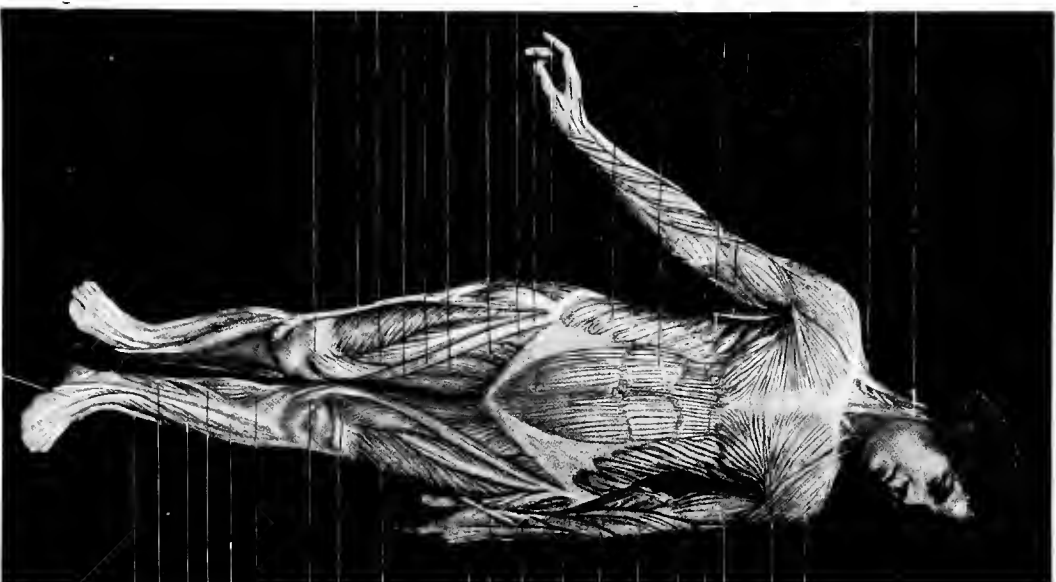

Deltoides

Pectoralis major

Biceps

Brachialis anticus

Supinator longus

Extensor carpi radialis longior

Extensor carpi radialis brevior

Extensor communis digitorum

Extensor ossis metacarpi pollicis
(abductor longus pollicis)

Extensor primi intermeti pollicis

Extensor communis digitorum

Vastus externus

Vastus internus

Sartorius (tendon)

Gastrocnemius

Tibialis anticus

Soleus

Extensor longus digitorum

Flexor communis digitorum

Peroneus longus

Extensor proprius pollicis



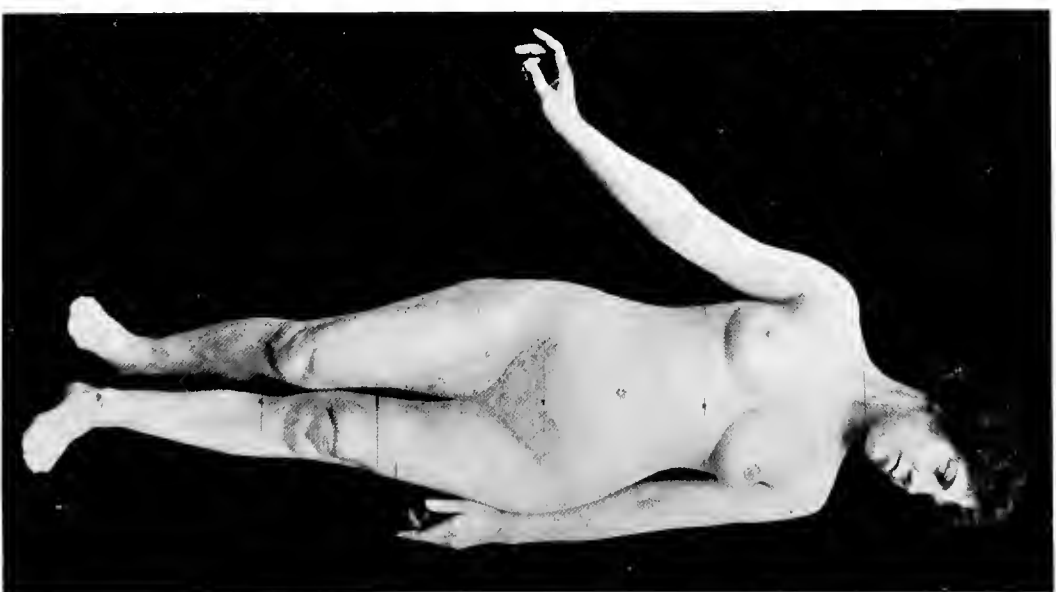

PLATE XXIX

Sterno-cleido-mastoidæus

Iætiſſimus dorsi
Obliquus externus



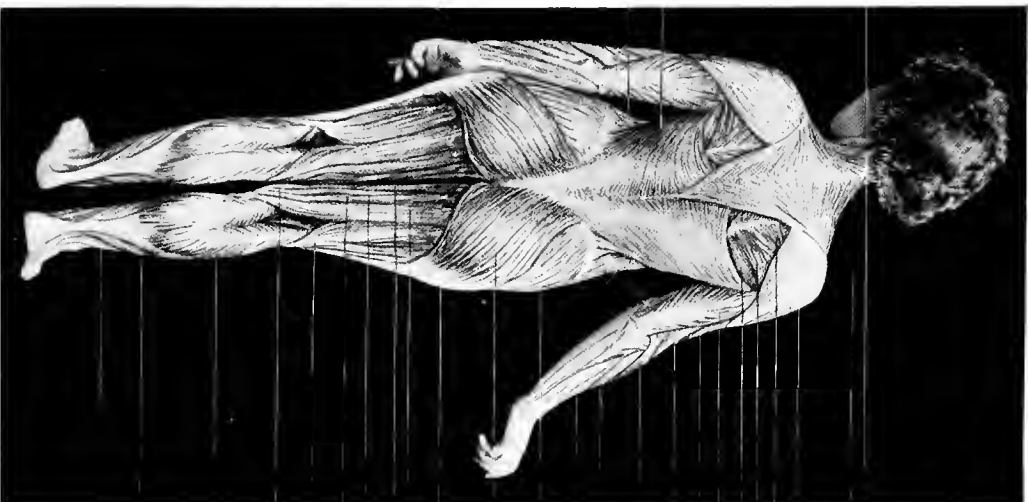

Splenius
Trapezius

Deltoidæus
Infraspinatus
Teres minor
Teres major
Triceps
Brachialis anticus
Supinator longus

Extensor carpi radialis longior
Extensor carpi radialis brevior
Extensores (?) pollicis

Gluteus medius

Gluteus maximus

(Fascia over trochanter
Semitendineus
Adductor longus
Græcillus
Seminembræosus
Biceps
Sartorius

Gastrocnemius

Soleus

Peroneus longus



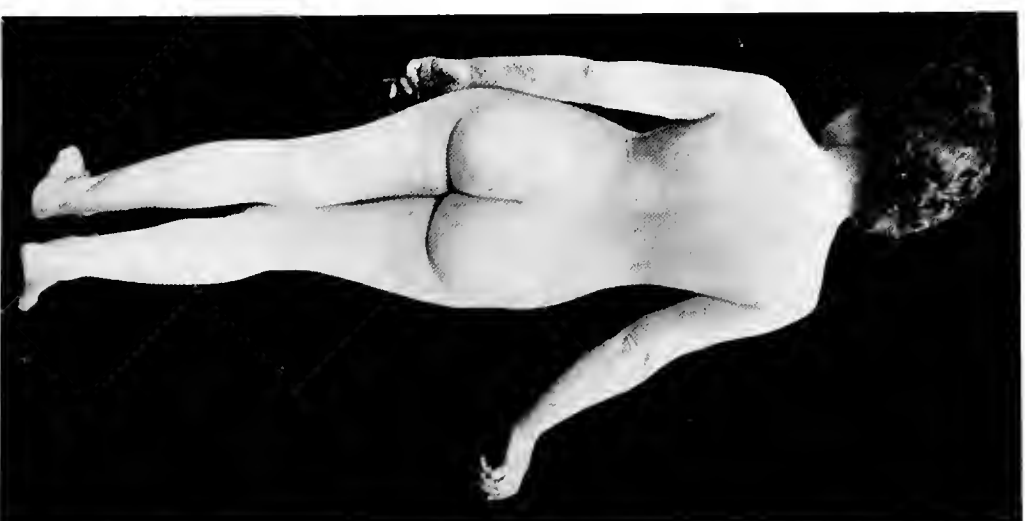

Trapezius
 Splenius
 Sternocleidomastoideus

PLATE XXX



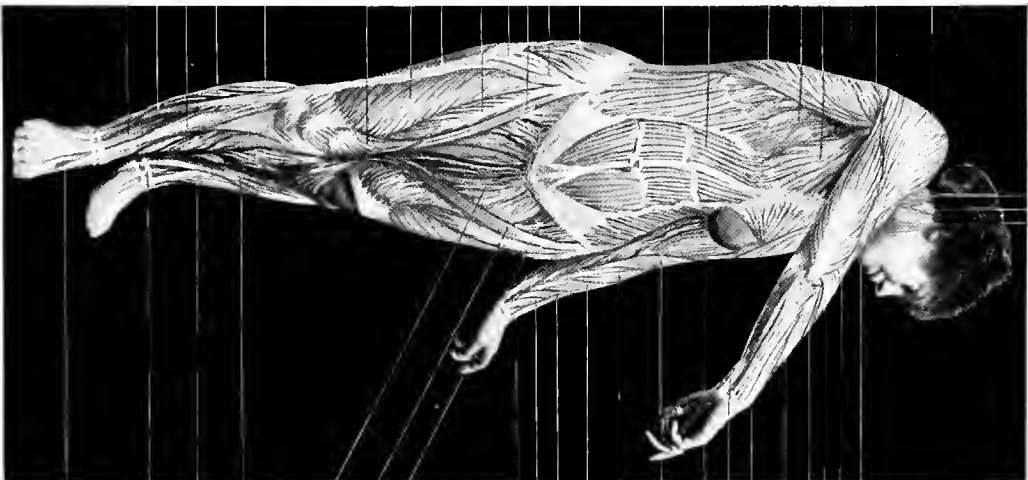

Deltoidens
 Teres minor
 Teres major
 Pectoralis major
 Serratus magnus
 Latissimus dorsi
 Rectus abdominis
 Obliquus externus
 Gluteus medius
 Tensor fasciae femoris
 Sartorius
 Gluteus maximus (fascia)
 Rectus femoris
 Biceps
 Vastus externus
 Vastus internus
 Gastrocnemius
 Soleus
 Tibialis anticus
 Peroneus longus
 Extensor longus digitorum

Brachialis anticus
 Supinator longus
 Extensor carpi radialis longior
 Extensor carpi radialis brevior
 Extensor communis digitorum
 Extensor carpi ulnaris
 Extensor communis digitorum
 Brachialis anticus
 Supinator longus
 Extensor carpi radialis longior
 Extensor carpi radialis brevior
 Extensor ossis metacarpi pollicis
 Extensor primi internodii pollicis
 Extensor communis digitorum

Psoas et iliacus
 Sartorius
 Adductor longus
 Tibialis anticus
 Extensor longus digitorum
 Extensor proprii pollicis
 Extensor proprii pollicis



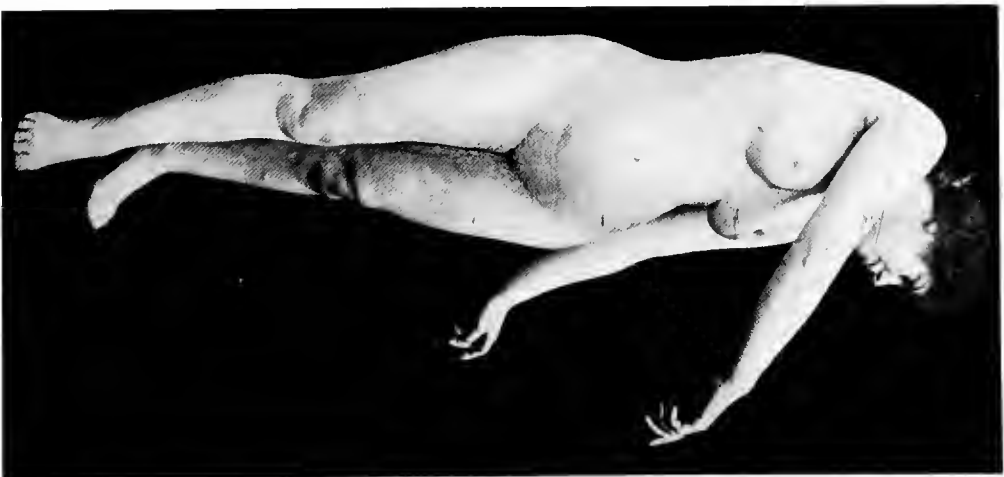

PLATE XXXI

Sterno-cleido-mastoideus

Extensor carpi radialis longior
 Extensor carpi radialis brevior
 Extensor communis digitorum
 Deltoides
 Biceps
 Triceps
 Brachialis anticus
 Supinator longus
 Extensor carpi radialis longior
 Extensor carpi radialis brevior
 Extensor ossis metacarpi pollicis
 Extensor primi internodii pollicis
 Extensor secundi internodii pollicis
 Extensor communis digitorum



Extensor minimi digiti
 Extensor carpi ulnaris
 Flexor carpi ulnaris

Splenius
 Trapezius
 Deltoides
 Infrapinnatus
 Teres major
 Rhomboides major
 Latissimus dorsi
 Obliquus externus
 Gluteus medius
 Gluteus maximus
 Tensor fasciae femoris
 Semitendinosus
 Semimembranosus
 Adductor magnus
 Sartorius
 Gracilis
 Biceps
 Gastrocnemius
 Soleus
 Peroneus longus



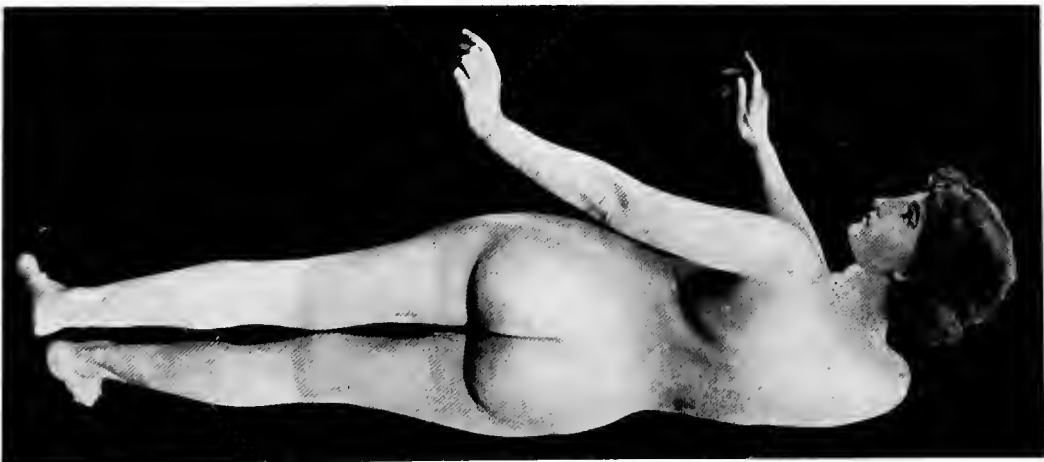

PLATE XXXII

Latissimus dorsi
Teres major
Deltoides
Pectoralis major
Coraco-brachialis
Biceps
Brachialis anticus
(Origin of flexors)



Serratus magnus
Rectus abdominis
Obliquus externus
Gluteus medius
Tensor fasciae femoris
Iliacus et psoas
Pectineus
Adductor longus
Adductor magnus
Rectus femoris
Vastus externus
Vastus internus
Gastrocnemius
Soleus
Tibialis anticus

Flexor carpi ulnaris
Flexor sublimis digitorum
et palmaris
Flexor carpi radialis
Pronator radii teres

Sartorius

(Tendinous expansion of
sartorius and inner
hamstrings)
Gastrocnemius

Soleus
Tibialis posticus
Extensor proprius hallucis

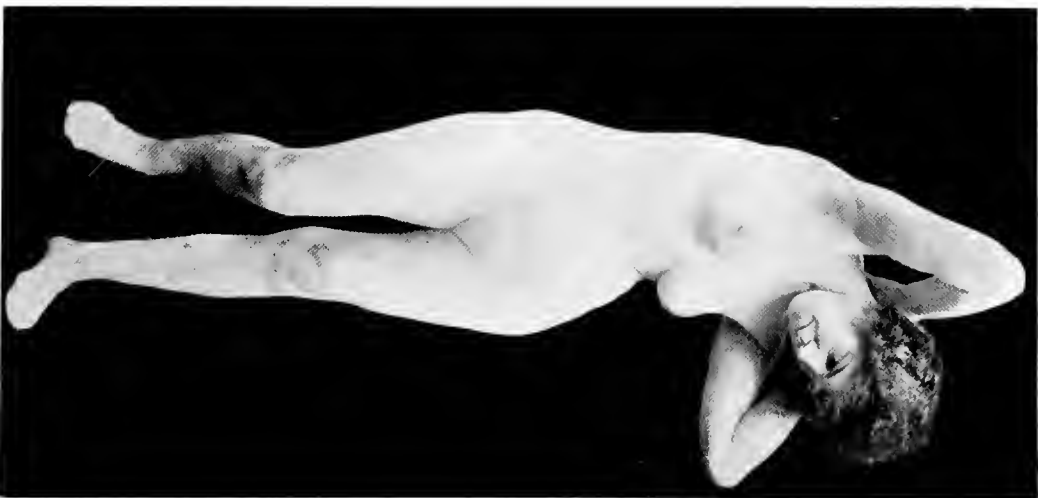

PLATE XXXIII



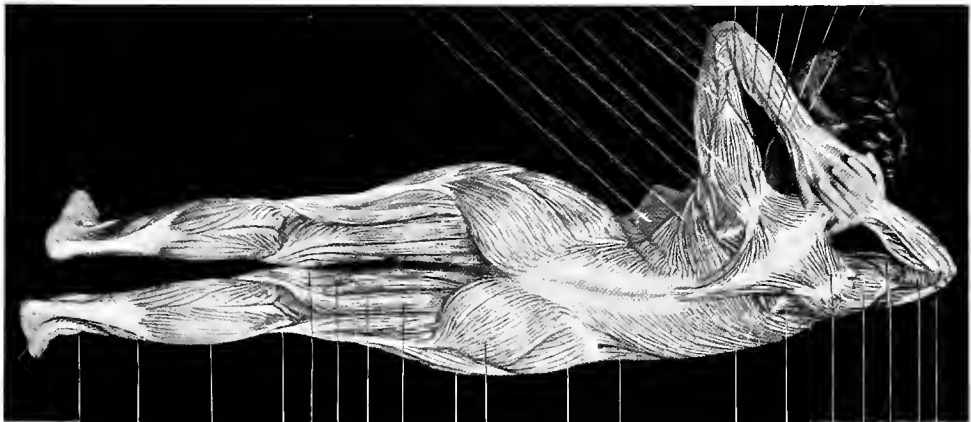

Extensor carpi ulnaris
(tendon)
Extensor communis digitorum
(tendon)
Extensor primi internodii
pollicis ossis metacarpi
pollicis
Extensor carpi radialis
brevior
Extensor carpi radialis
longior
Supinator longus
Biceps
Brachialis anticus
Deltoidens
Triceps
Teres major
Latissimus dorsi
Obliquus externus

Triceps (tendon)
Supinator longus
Biceps
Deltoidens
Trapezius
Teres major
Teres minor et
infraspinatus
Latissimus dorsi
Obliquus externus
Gluteus medius
Gluteus maximus
Tensor fasciae latae
Semitendinosus
Seminembranosus
Gracilis
Sartorius
Biceps (tendon)
Gastrocnemius
Soleus
Peronei (longus et brevis)



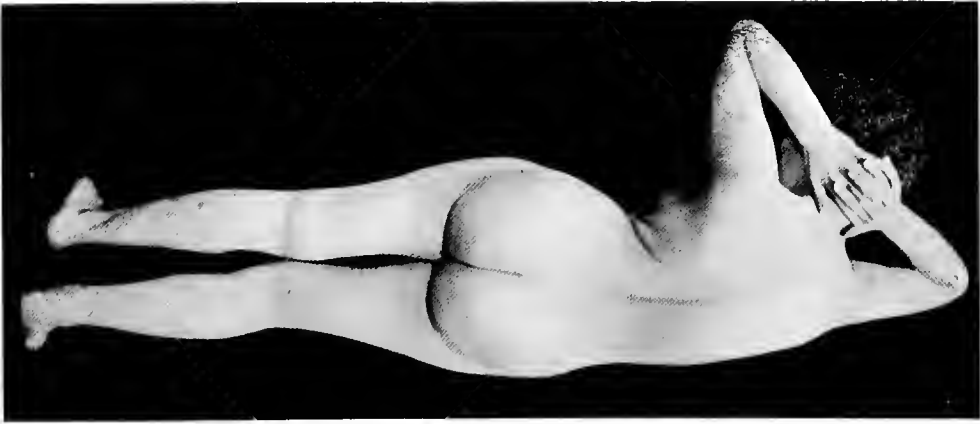

PLATE XXXIV

Deltoideus
 Biceps
 Brachialis anticus
 Supinator longus
 Flexor carpi radialis longior
 Flexor carpi radialis brevior
 Extensor ossis metacarpi pollicis
 Extensor primi internodii pollicis

Pectus abdominis
 Obliquus externus

Vastus internus
 Biceps

Gastrocnemius (inner head)
 Soleus

Soleus
 Tibialis posterior



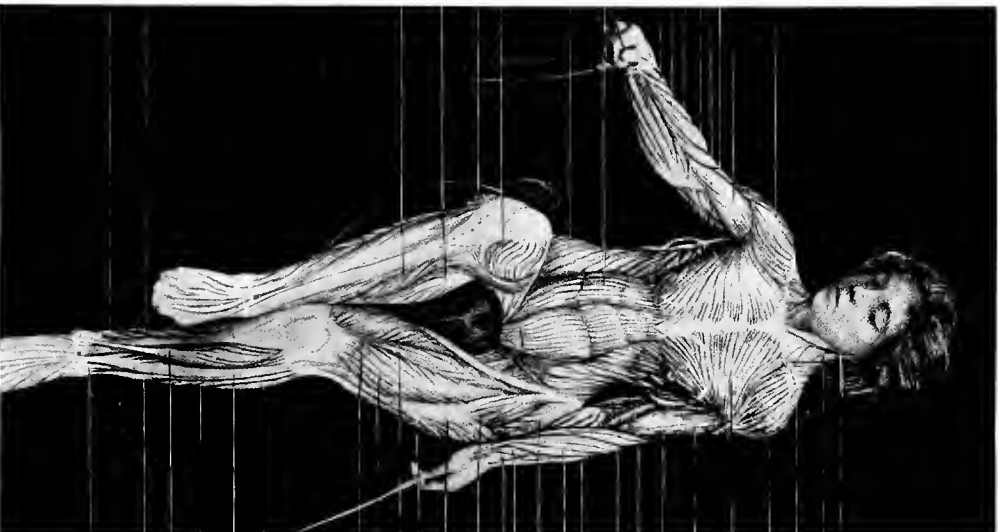

Sternalocleidomastoideus
 Scalenus (?)
 Trapezius
 Deltoideus
 Pectoralis major

Biceps
 Brachialis anticus
 Supinator longus
 Extensor carpi radialis longior
 Extensor communis digitorum
 Extensor carpi radialis brevior
 Gluteus medius
 Extensor ossis metacarpi pollicis
 Extensor primi internodii pollicis
 Tensor fasciae femoris
 Gluteus maximus (fascia)
 Biceps
 Pectus femoralis
 Vastus externus
 Vastus internus

Gastrocnemius
 Extensor longus digitorum
 Soleus
 Tibialis anticus
 Peroneus tertius (antion)
 Extensor minimi digiti (tendon)



PLATE XXXV

Supinator longus
 Brachialis anticus
 Triceps (and outline of breast)
 Biceps
 Pectoralis major
 Deltoides

Extensor carpi
 radialis longior
 Extensor carpi
 radialis brevior
 Extensor ossis
 metacarpi pollicis
 Extensor primi inter-
 nodii pollicis

Rectus abdominis
 Obliquus externus
 [tendon]
 Rectus femoris
 Vastus Internus
 Sartorius
 Adductor magnus
 Gracilis
 Gastrocnemius

Soleus

Tibialis anticus
 (tendon)
 Tibialis anticus
 (digitorum
 Extensor longus
 Peroneus tertius
 anticus)



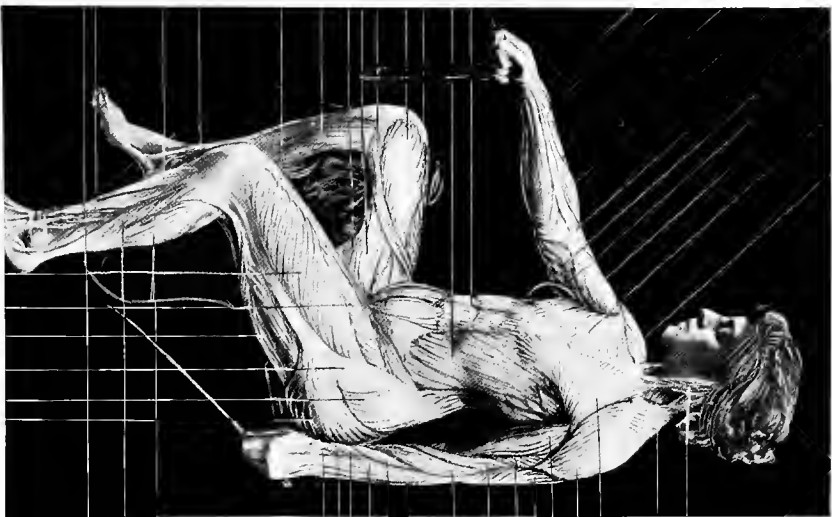

Vastus externus
 Rectus femoris
 Biceps
 Tensor fasciæ femoris
 Gluteus medius
 Gluteus maximus

Sternocleidomastoideus
 Trapezius

Pectoralis major
 Deltoides

Biceps
 Triceps
 Brachialis anticus
 Supinator longus

Extensor carpi radialis longior

Extensor carpi ulnaris
 Extensor carpi radialis brevior
 Extensor communis digitorum
 Extensor ossis metacarpi pollicis
 Extensor primi internodii pollicis
 Extensor indicis (tendon)

Gastrocnemius

Soleus

Peronei (longus et brevis)



PLATE XXXVI



Splenius

Latissimus dorsi
 Coraco-brachialis
 Biceps
 Triceps
 Brachialis anticus
 Gluteus medius
 Pronator radii teres
 Flexor carpi radialis
 Palmaris longus
 Flexor sublimis
 digitorum
 Flexor carpi ulnaris

Gluteus maximus

Gluteus medius

Tensor fasciæ femoris

Iliacus

Trapezius
 Levator anguli scapulae
 Sterno-cleido-mastoidæus
 Trapezius
 Deltoidæus
 Infraspinatus
 Teres minor
 Teres major
 Biceps
 Brachialis anticus
 Supinator longus
 Extensor carpi radialis longior
 Extensor carpi radialis brevior
 Extensor ossis metacarpi pollicis
 Extensor primi intermet. pollicis
 Extensor communis digitorum
 Extensor carpi ulnaris
 Flexor carpi ulnaris
 Flexor communis digitorum
 Anconeus
 Triceps
 Pectoralis major
 (strip of fascia)
 Vastus externus
 Rectus femoris
 Sartorius



PLATE XXXVII

Trapezius

Deltoidæus
Biceps
Supinator longus

Flexor carpi ulnaris
Flexor sublimis digitorum
Flexor carpi radialis
Pronator radii teres

Obliquus externus
Gluteus medius

Gluteus maximus

Adductor magnus
Gracilis
Sartorius
Seminembræosus

Gastrocnemius

Soleus
Tibialis posterior

Tibialis anticus (tendon)



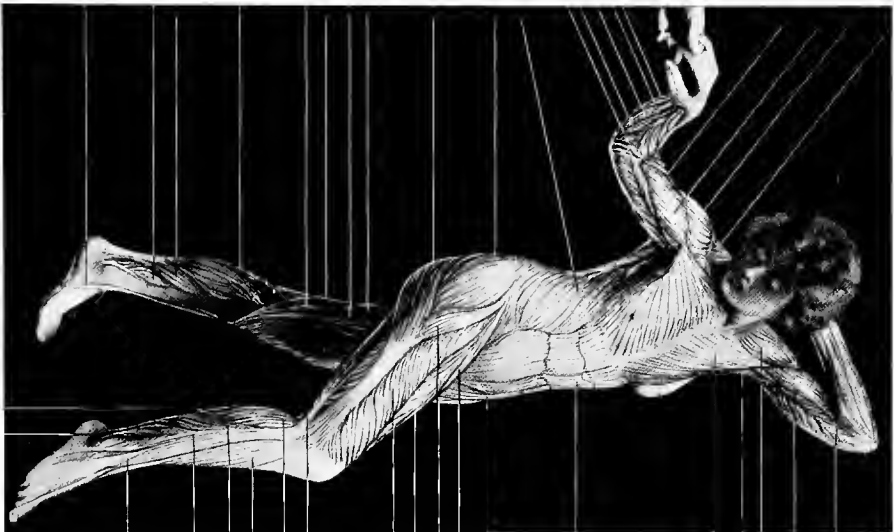

Gastrocnemius
Peroneus longus

Brachialis anticus
Biceps
Deltoidæus
Latissimus dorsi
Pectoralis major

Rectus abdominis

Sartorius (left)
Sartorius (right)
Tensor fasciæ femoris
Rectus
Vastus externus

Biceps (tendon)
Gastrocnemius
Tibialis anticus
Soleus
Peroneus tertius (anticus)

Extensor longus digitorum

PLATE XXXVIII

Extensor carpi radialis longior
Extensor carpi radialis brevior
Extensor communis digitorum
Extensor ossis metacarpi pollicis
Extensor primi internodii pollicis
Extensor carpi ulnaris

Trapezius
Infraspinatus
Teres minor
Deltoidaeus

Biceps
Brachialis anticus



Biceps
Triceps
Deltoidaeus
Teres major
Latissimus dorsi
Pectoralis major

Obliquus externus

Gluteus medius
Gluteus maximus
Tensor fasciae femoris

Rectus femoris
Vastus externus

(Tendons of long extensors of toes)

Peroneus tertius (tendon)

Flexor carpi ulnaris
Extensor carpi ulnaris
Extensor communis digitorum
Extensor carpi radialis longior
Supinator longus

Teres major
Latissimus dorsi

Gluteus maximus

(Origin of Biceps)

Biceps
Semitendinosus

Gastrocnemius

Soleus
Peronei (longus et brevis)



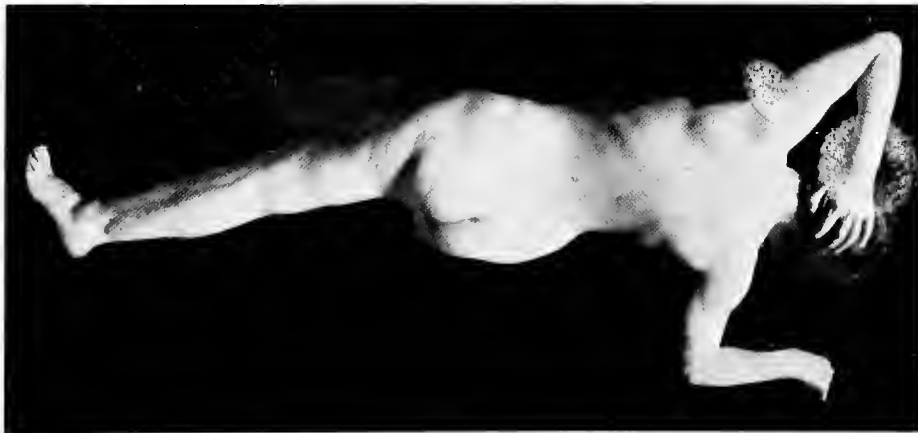

Extensor communis
digitorum
(and its tendon)

Longior
Extensor carpi radialis
Brachialis anticus
Triceps
Biceps

Sterno-cleido-mastoideus

Deltoides
Triceps
Biceps
Brachialis anticus
Supinator longus
Extensor carpi radialis
longior

Obliquus externus
Rectus abdominis
Tensor fasciae femoris
Iliacus
Sartorius
Adductor longus
Gracilis
Rectus femoris
Seminemembranosus
Vastus internus
(Patella)
(Inner hamstring
tendon)



Gastrocnemius
Soleus
Extensor proprius hallucis
(tendon)
Tibialis anticus (tendon)
Tibialis posticus (tendon)
Flexor longus hallucis
(tendon)

Anconeus
Flexor carpi ulnaris
Extensor carpi radialis brevis
Extensor carpi ulnaris
Extensor pollicis longus
Extensor pollicis longus
Extensor communis digitorum

Gitueus medius
Gitueus maximus
Tensor fasciae femoris
Rectus femoris
Vastus externus
Biceps
Gastrocnemius
Soleus
Peroneus longus (tendon)
Peroneus tertius (tendon)



PLATE XL

Brachialis anticus
 Biceps
 Triceps
 Rhomboideus major
 Deltoides
 Trapezius
 Sterno-cleido-mastoideus
 Splenius

Brachialis anticus

Biceps
 Supinator longus
 Extensor carpi
 radialis longior

Extensor communis
 digitorum et carpi
 ulnaris
 Extensor carpi ulnaris
 Triceps

Teres major
 Pectoralis major
 Latissimus dorsi
 Serratus magnus
 Obliquus externus
 Rectus abdominis
 Gluteus medius
 Tensor fasciae latae

Rectus femoris
 Biceps
 Vastus externus
 (strip of fascia of
 thigh)

Gastrocnemius
 Tibialis anticus
 Soleus
 Trifasciar longus
 digitorum
 Peroneus tertius
 ('anticus')



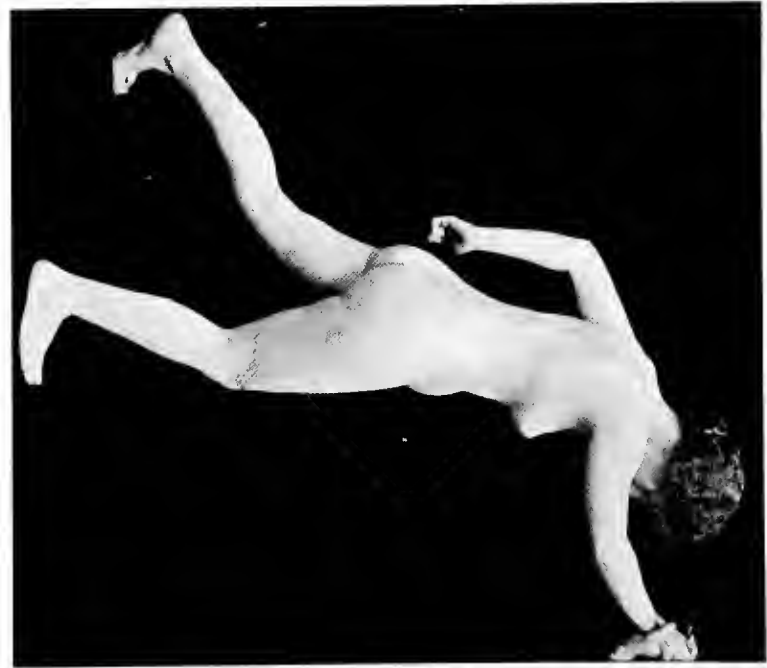

Pronator radii teres
 Supinator longus
 Flexor carpi radialis
 Flexor sublimis
 digitorum
 Flexor carpi ulnaris

Gluteus maximus

Biceps
 Semitendinosus
 Semimembranosus

Gracilis
 Sartorius
 Vastus internus
 Gastrocnemius

Soleus
 Tibialis posticus
 Tibialis anticus
 ('venter')

